Appendix

These diagrams have been commissioned by the Tribunal in order to help the reader understand the anatomy of the carpal tunnel and the median nerve.



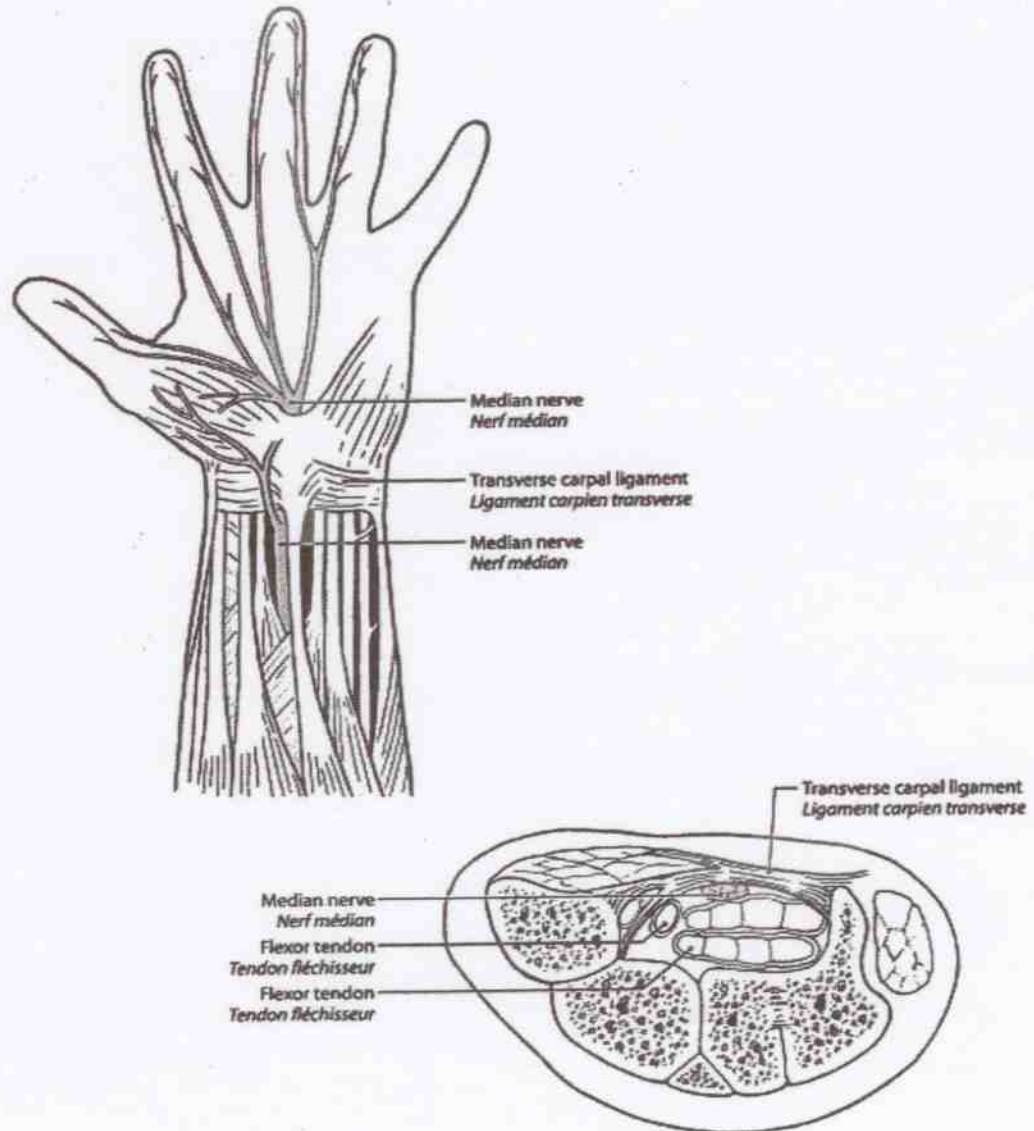

The median nerve and flexor tendons within the carpal tunnel
Le nerf médian et les tendons fléchisseurs dans le canal carpien

Figure 1

Carpal Tunnel Syndrome



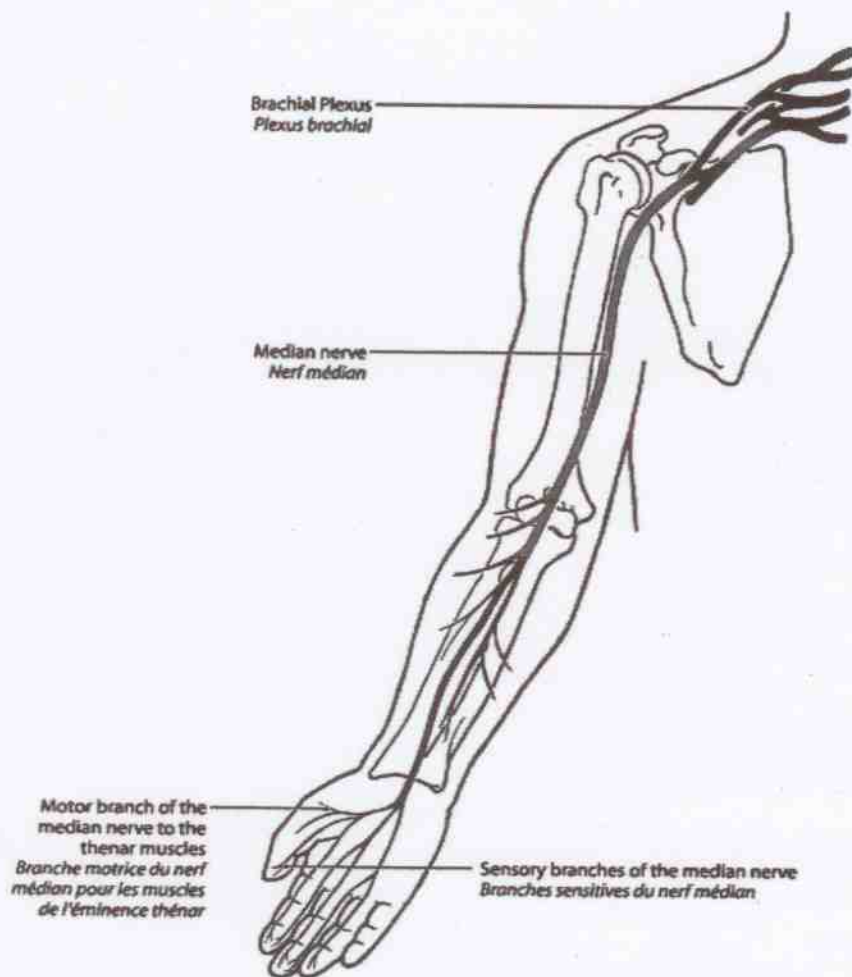

The median nerve
Le nerf médian

Figure 2

